CLINICAL REPORT

Veterinary Research Forum. 2017; 8 (3) 269 - 273

Veterinary Research Forum

Journal Homepage: vrf.iranjournals.ir

Cerebral astrocytoma in a sheep

Ghasem Farjanikish1*, Azizollah Khodakaram-Tafti², Omid Dezfoulian¹

¹ Department of Pathobiology, Faculty of Veterinary Medicine, Lorestan University, Khorramabad, Iran; ²Department of Pathology, School of Veterinary Medicine, Shiraz University, Shiraz, Iran.

Article Info	Abstract
Article history:	Astrocytoma as one of the most common central nervous system (CNS) tumors is rarely reported in veterinary literature. A 7-year-old Persian Lori-Bakhtiari ewe was presented to the
Received: 07 January 2017	clinic with a two months history of progressive blindness, nystagmus to the right, bilaterally
Accepted: 17 April 2017	decreased pupillary reflexes, head pressing and paddling. At necropsy, a whitish well-
Available online: 15 September 2017	circumscribed mass with dimensions of 3.50×2.50×1.50 cm was observed in the dorsal parietal
	lobe of the left cerebral hemisphere. Microscopically, the mass was well-circumscribed and
Key words:	highly cellular, consisted of round to elongated cells with scant and vacuolated cytoplasm with
	few, flaccid processes. The nuclei were round to oval with densely stippled chromatin and
Astrocytoma	indistinct nucleoli. Immunohistochemical analyses showed positive staining for vimentin, S100
Histopathology	and glial fibrillary acidic protein. Definitive diagnosis of cerebral protoplasmic astrocytoma was
Immunohistochemistry	made on the basis of the histopathological and immunohistochemical findings. This type of
Sheep	neoplasm should be included in the differential diagnosis of CNS lesions in the sheep.

© 2017 Urmia University. All rights reserved.

آستروسیتومای مغزی در یک رأس گوسفند

چکیدہ

آستروسیتوما به عنوان یکی از رایج ترین تومورهای دستگاه عصبی مرکزی به ندرت در منابع دامپزشکی گزارش می گردد. یک رأس میش هفت ساله نژاد لری- بختیاری ایرانی با سابقه دو ماه کوری پیش رونده، حرکت پاندولی کره چشم به سمت راست، کاهش دوطرفه واکنش های مردمکی، فشار سر بر اجسام سخت و دست و پا زدن به درمانگاه ارجاع داده شد. در کالبدگشایی، توده متمایل به سفید محصور شده ای با ابعاد ۱۸۵۰ × ۲/۵۰ × ۳/۵۰ سانتی متر در لوب آهیانه پشتی نیمکره چپ مغزی مشاهده شد. از لحاظ میکروسکوپی، توده، پرسلول و بامحدوده مشخص، حاوی سلول های گرد تا کشیده با سیتوپلاسم کم و حفره دار واجد زوائد سست اندک بود. هسته ها گرد تا بیضی شکل با کروماتین منقوطی متراکم و هستک های ایرمایی ایمونوهیستوشیمیایی رنگ آمیزی مثبت را برای 300گ پروتئین اسیدی فیریلی گلیال و ویمنتین نشان دادند. تشخیص نهایی بر پایه یافته های هیستوپاتولوژیکی و ایمونوهیستوشیمیایی داده شد. این نوع بدخیمی باید در تشخیص تفریقی ضایعات دستگاه عصبی مرکزی در گوسفند منظر مرا

واژه های کلیدی: آستروسیتوما، ایمونوهیستوشیمی، گوسفند، هیستوپاتولوژی

*Correspondence:

Ghasem Farjanikish. DVM, PhD

Department of Pathobiology, Faculty of Veterinary Medicine, Lorestan University, Khorramabad, Iran. **E-mail:** farjanikish.gh@lu.ac.ir

Introduction

Gliomas of are the most common type neuroectodermal-origin tumors in humans and animals.^{1,2} Glioma is a term including ependymoma, oligodendroglioma, glioblastoma, astrocytoma and their various subtypes and combinations.³ Astrocytoma is one of the most common central nervous system (CNS) tumors in animals. The tumor, being well-differentiated. is a diffusely infiltrative neoplasm of astrocytes and occurs most commonly in the pyriform lobe, convexity of the cerebral hemisphere, thalamus and hypothalamus, midbrain and rarely in the cerebellum and spinal cord.^{1,4,5} Astrocytomas in humans are heterogeneous groups of malignant neoplasms with clinical, radiographical and histological features with typically having a bimodal age distribution. Brainstem is more commonly affected in childhood, whereas cerebral astrocytomas are more common in middle age.6

Neoplastic cells typically have obvious astrocytic appearances histologically, although this can sometimes be difficult to distinguish from reactive astrocytosis, particularly in biopsy specimens taken from the periphery of an infiltrating mass. All astrocytic tumors share the common characteristic of being highly cellular with peripheral invasion into the neuroparenchyma and stain consistently immunopositive for glial fibrillary acidic protein (GFAP).⁶

Astrocytoma has been reported so far in dog (especially brachycephalic breeds), cat, pig, cattle and goat.⁶⁻¹⁰ The present study describes the clinical, histopathological and immunohistochemical characteristics of an astrocytoma in the cerebrum of a sheep.

Case Description

A 7-year-old Persian Lori-Bakhtiari ewe was presented with a 2-month history of blindness and behavioral disorders. Neurological examinations revealed nystagmus to the right, bilaterally decreased pupillary reflexes, head pressing and paddling.

The ewe was euthanized because of poor prognosis and a post-mortem examination was performed. At necropsy, gross pathological findings were limited to the brain. A whitish, firm and well-circumscribed mass, with a regular surface of approximately $3.50 \times 2.50 \times 1.50$ cm was observed in the dorsal parietal lobe of the left hemisphere. The cut surfaces were soft, gray and homogeneous (Fig. 1). No macroscopical involvement of the meninges or periosteum of the skull and no macroscopically observed metastases were found in other organs.

The appropriate samples of the tumoral mass were fixed in 10% neutral buffered formalin, dehydrated in graded ethanol, cleared in xylene and embedded in paraffin wax. The sections with 5 μ m thickness were

stained with hematoxylin and eosin (H&E) and studied microscopically. In order to establish a final diagnosis of the neoplasm, the following antibodies were applied in appropriate dilutions on the brain sections: anti-protein S100 (polyclonal rabbit code No.IS504; Dako, Glostrup, Denmark), anti-glial fibrillary acidic protein (GFAP, Clone CF2, 1/300; Dako), p53 (Clone DO-7; Dako), antiepidermal growth factor receptor (EGFR, Clone H11, 1/100: Dako), epithelial membrane antigen (EMA, Clone E29, RTU, Dako), vimentin (Clone V9; Dako), neuron specific enolase (NSE, Clone BBS/NC/VI-H14, RTU, Dako) and oligodendrocyte transcription factor (Polyclonal antibody anti-olig 2, EMD Millipore Corp., Billerica, MA). Primary antibody was detected by EnVision™+/HRP Mouse code K4001 (Dako) and visualized with 3,3'-diaminobenzidine (DAB) as chromogen. Counterstaining was performed with Mayers hematoxylin.

Microscopical lesions were limited to the cerebrum. The tumor was well-circumscribed, densely cellular and encapsulated. Cellular density within these areas was higher than that within normal areas of nervous tissue. The tumor was composed of neoplastic cells with scant and vacuolated cytoplasm with few, flaccid processes and round to oval nuclei with densely stippled chromatin and indistinct nucleoli (Fig. 2).

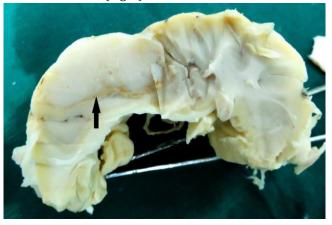

Fig. 1. The mass (arrow) was firm and well-circumscribed with a soft and homogeneous appearance suspected to astrocytoma.

The central portion of the neoplasm contained multiple necrotic foci and vascular proliferation. The remaining neoplastic cells possessed intermediate cellular morphologies and rare mitotic figures were observed. No invasion was detected in adjacent brain tissue. Immunohistochemically, the neoplastic cells were labelled moderately for GFAP (Fig. 3) and strong diffusely for S100 and vimentin (Fig. 4), but had no expression to other markers.

Based on histopathological and immunohistochemical findings of the mass, the tumor was diagnosed as a protoplasmic form of astrocytoma.



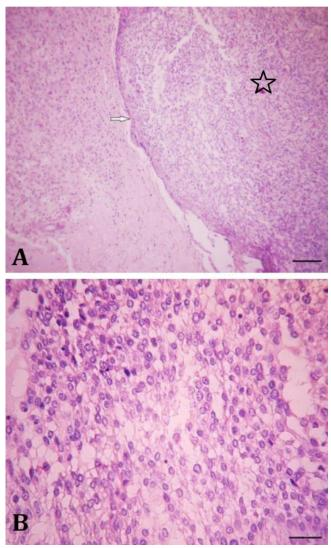

Fig. 2. A) Microscopical examination revealed a densely cellular and encapsulated mass (arrow). Cellular density within these areas was higher than that of normal areas of nervous tissue (Asterisk), (H & E, Bar = 150 μ m); B) The neoplastic cells have scant and vacuolated cytoplasm with few, flaccid processes and round to oval nuclei (H & E, Bar = 40 μ m).

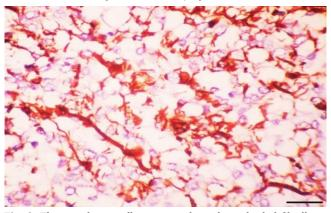

Fig. 3. The neoplastic cells stain moderately with glial fibrillary acidic protein (Bar = $20 \mu m$).

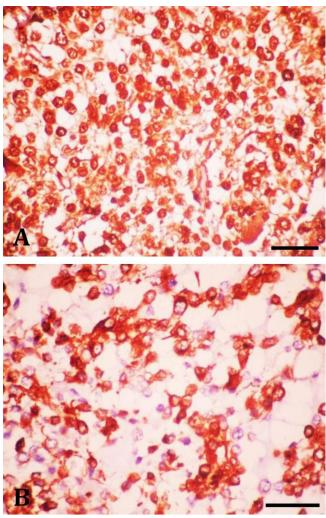

Fig. 4. A) The neoplastic cells show strong positive reactivity for S100 (Bar = $25 \mu m$); B) The neoplastic cells express vimentin (Bar = $20 \mu m$).

Discussion

Primary tumors of the CNS are rarely reported in domestic animals, except in the dog.^{4,7,11,12} Glial tumors such as astrocytoma are the most common primary CNS tumors in humans, dogs and cats.^{1,2} To date, very few cases of primary CNS tumors have been reported in sheep including medulloblastoma in lambs,¹³ ependymoma in a Suffolk sheep aged <1 year,¹⁴oligodendroglioma in a 1-year-old male Iranian fat-tailed sheep¹⁵and more recently, glioblastoma with oligodendroglioma component in a 6-year-old Sardinian breed ewe.¹⁶

The world health organization classification is widely adapted to classify astrocytomas, in which the groups are designated as low-grade gliomas (grade I or II), diffuse astrocytoma (grade II), anaplastic astrocytoma (grade III) or glioblastoma multiforme (grade IV). The tumor grade of astrocytoma includes fibrillary, gemistocytic and protoplasmic types.^{1,5,19} Protoplasmic astrocytomas are unusual and rare variants of diffuse astrocytomas composed of stellateshaped astrocytes with short and delicate processes and a prominent background of microcysts.¹² Histological grading criteria include cell density, cellular and nuclear pleomorphism, nuclear hyperchromatism, presence of mitotic figures and necrosis. According to these criteria, the present case falls into the diffuse protoplasmic type. In the present case, the tumor seems to be predominantly composed of neoplastic cells showing scant and vacuolated cytoplasm with few, flaccid processes, resembling at least a protoplasmic astrocytoma. This subtype is considered a rare variant of diffuse astrocytoma.

In humans, astrocytoma is usually single tumor most often occurs in the third and fourth decades of life and males are affected more often than females. Protoplasmic astrocytoma is unusual and is most often found in the cerebrum in children and young adults.¹⁹ In this ewe, the tumor was located in the dorsal parietal lobe of the left hemisphere.

Clinical signs in animals with astrocytoma vary depending on the location of the tumor in the CNS. The most common signs include behavioral changes, ataxia, tetraparesis, seizures, circling and abnormal cranial nerve and proprioceptive reflexes.¹⁷ The animal in the present report showed neurological signs including nystagmus to the right, bilaterally decreased pupillary reflexes, head tilt, head pressing and paddling.

In humans, genetic alterations such as inactivation of p53, amplification and rearrangement of platelet-derived growth factor receptor A and changes in integrin expression have been associated with the progression of astrocytic tumors from low to high grade. Radiation can also induce tumors in the CNS, usually after years of radiation therapy, including poorly differentiated sarcomas, gliomas and meningiomas.^{18,19} Some reports have demonstrated that occurrence of astrocytoma in dogs and cats can be related to genetic alterations such as inactivation of p53 and overexpression of EGFR.^{20,21}

The treatment of choice for brain tumors including surgical removal²²and computerized tomography has been used to diagnose and localize tumors and facilitate their removal.²³ The treatment of astrocytoma is a challenge in veterinary medicine. Corticosteroids are frequently used as palliative therapy and can reduce the vascular permeability, exert cytotoxic effects on tumors, inhibit tumor formation and decrease cerebrospinal fluid production.²⁴ There is a controversy concerning the benefits of surgical excision of CNS tumors in animals. However, whether in humans or animals, surgical debulking followed by radiation therapy provides the best prognosis for most tumors.²³

In this case, histopathological and immunohistochemical findings confirm astrocytoma accordance with the well-documented diagnosis for protoplasmic astrocytoma in the literature.^{5,10,11,21,28} Most astrocytomas are GFAP, S100 and vimentin positive. Interestingly, cytokeratin and epidermal growth factor are sometimes positive as well. Differential diagnoses for these lowgrade tumors include oligodendroglioma, higher-grade ependymoma, gliosis, tumors, fibrillar reactive demyelinating disease and cerebral infarcts. It is realized that expression of EMA is demonstrated in some glial tumors in animals.²⁵ However, this marker is considered as a potentiated antibody for differentiation of ependymoma from glial tumors in humans.²⁶ Moreover, EGFR overexpression appears in nearly half of individuals with glioblastoma multiforme.²⁷ Herein, our immunohistochemical data in sheep reported in this work are largely in agreement with those reported in other domestic animals and also, in humans.^{6,23,28}

On the basis of histological and immunohistochemical findings, a diagnosis of protoplasmic astrocytoma was made which is a rare variant of diffuse astrocytoma. To the best of our knowledge, this is a rare reported case of astrocytoma in sheep. This type of neoplasm should be included in the differential diagnosis of CNS lesions in the sheep.

Acknowledgments

The authors appreciatively thank Mr. Ghasem Yousefi from the Department of Pathology, School of Veterinary Medicine, Shiraz University, Shiraz, Iran for technical assistance.

References

- Koestner A, Higgins RJ. Tumors in domestic animals. 4th ed. Berkeley, USA: University of California Press 2008; 699-703.
- 2. Santana FF, Serakides R, Graca DL. Pilocytic astrocytoma in a cat. Vet Pathol 2002; 39: 759-761.
- McKeever PE, Boyer PJ. The brain, spinal cord, and meninges. In: Mills SE (Eds). Steenbergs diagnostic surgical pathology. 4th ed. Philadelphia, USA: Lippincott Williams & Wilkins 2004: 399-503.
- 4. Summers BA, Cummings JF, Lahunta A. Veterinary neuropathology, St. Louis, USA: Mosby 1995; 35-401.
- 5. Wilson PE, Oleszek JL, Clayton GH. Pediatric spinal cord tumors and masses. J Spinal Cord Med 2007; 30: 515-520.
- 6. Burger PC, Scheithauer BW. Tumors of the central nervous system. In: Rosai J (Eds). Atlas of tumor pathology. Washington, USA: Armed forces institute of pathology 1994; 25-107.
- Fankhauser R, Luginbuhl H, McGrath JT. Tumors of the nervous system. Bull World Health Organ 1974; 50: 53-69.

- 8. Higgins RJ. Tumors of the nervous system. Part I. Pathology. In: Theilenand GH, Madewell BR (Eds). Veterinary cancer medicine, Philadelphia, USA: Lea & Febiger 1987; 602-606.
- 9. Cordy DR. Tumors of the nervous system and eye. In: Moulton JE (Ed). Tumors in domestic animals. Berkeley, USA: University of California Press 1990; 430-433.
- 10. Delas Mulas JM, Bautista MJ, Fernando CM, et al. Fibrillary astrocytoma in a goat: Pathologic, immunohistochemical, and ultrastructural study. J Vet Diagn Invest 1996; 8: 387-389.
- 11. Frenier SL, Kraft SL, Moore MP, et al. Canine intracranial astrocytomas and comparison with the human counterpart. Compend Contin Educ Small Anim 1990; 12: 1422-1433.
- 12. Meuten DJ. Tumors in domestic animals. 4th ed. Berkeley, USA: University of California Press 2008; 723-738.
- 13. Cotchin E. Spontaneous tumors in young animals. Proc R Soc Med 1975; 68: 653-655.
- 14. Elsinghorst TA. First cases of animal diseases published since 2000. 5. Sheep. Vet Q 2003; 25: 165-169.
- 15. Derakhshanfar A, Mozaffari AA. First report of oligodendroglioma in a sheep. J S Afr Vet Assoc 2010; 81: 114-115.
- 16. Pintus D, Marruchella G, Masia M, et al. Glioblastoma with oligodendroglioma component in a ewe. J Vet Diagn Invest 2016; 28(4): 449-454.
- 17. Zaki FA, Hurvitz AI. Spontaneous neoplasms of the central nervous system of the cat. J Small Anim Pract 1976; 17: 773-782.
- 18. Kim KE, Kim KU, Kim DC, et al. Cytogenetic characterizations of central nervous system tumors: The first comprehensive report from a single institution in Korea. J Korean Med Sci 2009; 24: 453-460.

- Lopes MS, Vandenberg SR. Tumors of the central nervous system. Fletcher DM (Ed). Diagnostic histopathology of tumors. 2nd ed. Philadelphia, USA: Churchill Livingstone 2002; 1607-1677.
- 20. Aloisio F, Jonathan ML, Edwards JF. Immunohistochemical features of a feline spinal cord gemistocytic astrocytoma. J Vet Diagn Invest 2008; 20: 836-838.
- 21. Stoica G, Kim HT, Hall DG, et al. Morphology, immunohistochemistry, and genetic alterations in dog astrocytomas. Vet Pathol 2004; 41: 10-19.
- 22. De Lahunta A. Veterinary neuroanatomy and clinical neurology. Philadelphia, USA: WB Saunders 1977; 667-669.
- 23. Siso S, Lorenzo V, Ferrer I, et al. An anaplastic astrocytoma (optic chiasmatic-hypothalamic glioma) in a dog. Vet Pathol 2003; 40: 567-569.
- 24. Montgomery DL. Astrocytes: Form, functions, and roles in disease. Vet Pathol 1994; 31(2): 145-167.
- 25. Yamada M, Nakagawa M, Yamamoto M, et al. Histopathological and immunohistochemical studies of intracranial nervous-system tumors in four cattle. J Comp Pathol 1998; 119(1): 75-82.
- 26. Hitchcock E, Morris CS. Cross reactivity of antiepithelial membrane antigen monoclonal for reactive and neoplastic glial cells. J Neurooncol 1987; 4(4): 345-352.
- 27. Voelzke WR. Petty Glenn WJ, Lesser GJ. Targeting the epidermal growth factor receptor in high-grade astrocytomas. Curr Treat Options Oncol 2008; 9(1): 23-31.
- 28. Da Silva EO, Dos Reis AF, Bracarense1 AP. Canine cerebellar protoplasmic astrocytoma: clinical, histopathological and immunohistochemical features. Braz J Vet Pathol 2010; 3(2): 131-136.